

# The diagnostic performance of shear-wave elastography combined with ultrasound and magnetic resonance imaging in breast lesions: A single center retrospective study

\*Wen-Yan Zhou<sup>1,A–F</sup>, \*Lian-Lian Zhang<sup>1,A–F</sup>, Xiao Zhou<sup>1,A–F</sup>, Xian-Bin Pan<sup>1,A–C,E,F</sup>, Long-Xiu Qi<sup>2,A,C,E,F</sup>

<sup>1</sup> Department of Ultrasound, Yancheng No. 1 People's Hospital (The First People's Hospital of Yancheng), Affiliated Hospital of Medical School, Nanjing University, China

<sup>2</sup> Department of Radiology, Yancheng No. 1 People's Hospital (The First People's Hospital of Yancheng), Affiliated Hospital of Medical School, Nanjing University, China

A – research concept and design; B – collection and/or assembly of data; C – data analysis and interpretation;

D – writing the article; E – critical revision of the article; F – final approval of the article

Advances in Clinical and Experimental Medicine, ISSN 1899–5276 (print), ISSN 2451–2680 (online)

Adv Clin Exp Med. 2026

## Address for correspondence

Long-Xiu Qi

E-mail: Lx080306520@163.com

## Funding sources

None declared

## Conflict of interest

None declared

\*Wen-Yan Zhou and Lian-Lian Zhang contributed equally to this work.

Received on July 2, 2024

Reviewed on January 17, 2025

Accepted on March 31, 2025

Published online on August 1, 2025

## Cite as

Zhou WY, Zhang LL, Zhou X, Pan XB, Qi LX. The diagnostic performance of shear-wave elastography combined with ultrasound and magnetic resonance imaging in breast lesions: A single center retrospective study [published online as ahead of print on August 1, 2025]. *Adv Clin Exp Med*. 2026. doi:10.17219/acem/203584

## DOI

10.17219/acem/203584

## Copyright

Copyright by Author(s)

This is an article distributed under the terms of the Creative Commons Attribution 3.0 Unported (CC BY 3.0) (<https://creativecommons.org/licenses/by/3.0/>)

## Abstract

**Background.** Breast cancer remains a major healthcare challenge, highlighting the need for early and accurate diagnosis. Shear-wave elastography (SWE), an ultrasound-based imaging technique that quantifies tissue elasticity, has emerged as a promising tool. Recent studies suggest that SWE may provide additional diagnostic value when used alongside conventional imaging methods.

**Objectives.** This study aimed to assess the diagnostic performance of SWE when combined with conventional ultrasound and magnetic resonance imaging (MRI) in the evaluation of breast lesions.

**Material and methods.** This retrospective study included patients with breast lesions who underwent SWE, conventional ultrasound and MRI. The diagnostic performance of each modality was evaluated individually and in combination. Histopathological results served as the gold standard for diagnosis. Key performance metrics – sensitivity, specificity, positive predictive value (PPV), negative predictive value (NPV), and overall accuracy – were calculated for each imaging approach.

**Results.** A total of 99 patients were included in the study, comprising 64 with benign lesions and 35 with malignant lesions. Malignant lesions were generally larger and exhibited distinct imaging characteristics across ultrasound, SWE and MRI. When assessed individually, SWE, ultrasound and MRI showed comparable diagnostic accuracy (64.6%, 62.6% and 62.6%, respectively). However, combining all 3 modalities significantly improved diagnostic performance, yielding sensitivity, specificity, PPV, NPV, and overall accuracy of 94.3%, 89.1%, 82.5%, 96.6%, and 90.9%, respectively ( $p < 0.001$ ). The area under the curve (AUC) for the combined approach was significantly higher than for any single modality (0.917 vs 0.642, 0.627 and 0.633;  $p < 0.001$ ).

**Conclusions.** While SWE alone offers diagnostic performance comparable to that of ultrasound and MRI individually, its greatest value lies in combination with these imaging modalities. Integrating ultrasound, SWE and MRI significantly enhances diagnostic accuracy, sensitivity and specificity, offering a promising multimodal approach for more reliable differentiation between benign and malignant breast lesions.

**Key words:** breast cancer, magnetic resonance imaging, ultrasonography, shear-wave elastography, breast diseases

## Highlights

- Advanced breast imaging with shear-wave elastography (SWE): Combining SWE with conventional ultrasound and MRI provides a state-of-the-art, triple-modality breast imaging strategy for superior diagnostic confidence.
- Shear-wave elastography leads in diagnostic precision: SWE offers higher specificity (65.6%) and a significantly improved positive predictive value (PPV = 50%) compared to traditional ultrasound and MRI alone.
- Unmatched accuracy in breast lesion diagnosis: Integrating ultrasound, SWE and MRI achieves an impressive 90.9% overall diagnostic accuracy, setting a new standard in breast cancer screening.
- Enhanced sensitivity and specificity with multimodal imaging: This combined workflow boosts sensitivity to 94.3% and specificity to 89.1%, reducing both false positives and false negatives.
- Early detection and better outcomes: Incorporating SWE into routine breast imaging can accelerate early breast cancer detection, leading to improved patient outcomes and more efficient care pathways.

## Background

Cancer is a disease characterized by the uncontrolled proliferation of abnormal cells within the body. It disrupts the usual regulatory processes that govern cellular growth and proliferation. Among different types of cancers, breast cancer is a prominent cause of cancer-related deaths in women.<sup>1</sup> According to GLOBOCAN 2018, there were over 2 million new breast cancer cases, making it the most frequently diagnosed cancer among women in 154 of the 185 countries assessed.<sup>2</sup> Its epidemiological spread has not only highlighted disparities in incidence between developed and developing nations, but also brought to the fore the critical role of early diagnosis.<sup>3</sup> Early-stage detection, primarily through mammographic screenings, can improve 5-year survival rates to over 90% in developed countries.<sup>2,4</sup> However, in low-income countries, where diagnosis often occurs at more advanced stages, 5-year survival rates can fall below 40%.<sup>2–4</sup> Therefore, early and accurate diagnosis is crucial for improving patient outcomes.

To distinguish between benign and malignant breast disease, traditional imaging modalities such as mammography, ultrasonography and magnetic resonance imaging (MRI) are typically employed.<sup>5</sup> The choice of modality depends on the patient's age and clinical scenario. For example, in patients under 30 years of age presenting with a palpable breast mass, the National Comprehensive Cancer Network (NCCN)<sup>6</sup> and the American College of Radiology (ACR) recommend breast ultrasonography as the initial imaging modality.<sup>7</sup> When evaluating with ultrasound, the breast imaging-report and data system (BI-RADS) using ACR is commonly used as an assessment tool to assist imaging report interpretation,<sup>8</sup> which reportedly has a high sensitivity of 74% and specificity of 84%.<sup>9</sup> However, while these traditional methods are effective in initial screening, they have limitations in specificity, often leading to unnecessary biopsies and overtreatment. This limitation calls for the development of more advanced imaging techniques to reduce false positives and improve the diagnostic accuracy of breast cancer detection.

In this context, advanced imaging modalities have emerged as valuable adjuncts to traditional methods. For instance, transmission electron microscopy (TEM) provides high-resolution visualization of cellular ultrastructure, enabling a deeper understanding of cellular components such as the cytoskeleton, membrane systems and organelles. This technique has shown potential in the study of breast cancer, offering insights into the morphology and structural changes at the cellular level.<sup>10</sup> Although TEM is more commonly used in research and pathology studies, its ability to identify subcellular features may have diagnostic implications in the future.

Another advanced technique is ultrasound elastography, which builds upon traditional grayscale ultrasound by assessing tissue stiffness. Two primary elastography methods have been explored: static elastography and shear-wave elastography (SWE). Static elastography provides qualitative information about the stiffness, allowing for better differentiation between benign and malignant lesions.<sup>11,12</sup> However, its application is limited due to the similar diagnostic performance as conventional ultrasound and inconsistency among multiple observers.<sup>13,14</sup> In contrast, SWE offers a more advanced and quantitative approach, providing objective measurements of lesion stiffness in kilopascals (kPa).<sup>15</sup> Studies have shown that SWE can yield accurate information with regard to benign or malignant differentiation of solid breast masses.<sup>15,16</sup> A recent meta-analysis by Langdon et al. indicated that SWE may be useful in downgrading BI-RADS 4A lesions or upgrading BI-RADS 3 lesions.<sup>17</sup> Despite its apparent advantages, SWE has not yet been recommended by current guidelines. This is largely due to several factors, including the lack of standardized diagnostic thresholds for SWE parameters, operator dependency and limited multicenter validation studies. Additionally, the high cost of elastography-capable ultrasound devices poses a significant challenge, especially for resource-limited healthcare settings.<sup>5,18</sup> These barriers hinder the widespread adoption of SWE, even though its diagnostic potential has been demonstrated.

## Objectives

There is currently limited research on the combined use of SWE with conventional imaging modalities such as ultrasound and MRI. Our study addresses this gap by exploring the diagnostic potential of this multimodal approach. By leveraging the complementary strengths of these imaging techniques and addressing key barriers, we hope to facilitate the integration of SWE into standardized clinical guidelines, thereby advancing the precision and efficiency of breast cancer diagnosis.

This retrospective study aims to assess the diagnostic efficacy of combining SWE with ultrasound BI-RADS classification and MRI in distinguishing between benign and malignant breast lesions.

## Materials and methods

### Study design

This was a single-center retrospective study.

### Participants

Patients included in this study were individuals with benign or malignant breast lesions who were diagnosed and treated by surgery. All cases were confirmed and classified the lesions into either benign group or malignant group through pathological evidence. The inclusion criteria were: 1) patients who underwent breast SWE, ultrasound and MRI before surgery in Yancheng No. 1 People's Hospital (The First People's Hospital of Yancheng), Affiliated Hospital of Medical School, Nanjing University (Nanjing, China); 2) resection of the lesion site in the breast and pathological examination were performed in this hospital; and 3) complete clinical data. The exclusion criteria were: 1) a history of prior breast surgeries or chemoradiation therapy; 2) coexisting malignancies; 3) metastatic diseases; 4) indeterminate pathology findings; 5) breast implant(s); 6) current pregnancy or breastfeeding status; 7) breast lesions exceeding 3 cm; 8) contraindications for MRI; and 9) critical illness.

### Variables

Patient demographic and clinical data included: age, body mass index (BMI), family history of cancer, menstrual status, lesion type, lesion size, nodal involvement, lesion location, and histological grade. The single modality evaluation using either SWE, ultrasound or MRI was documented. A combination diagnosis, combining all 3 modalities, was performed using the existing information to comprehensively reassess included lesions. The above examination used the 2013 BI-RADS guidelines issued by the ACR to evaluate the lesions.<sup>8</sup> Pathologic diagnoses

were used as the gold standard. If the imaging diagnosis matched with pathology, it was then considered a true positive. Otherwise, it was defined as a false positive.

## Data measurement

### Ultrasonic examination

A senior sonographer performed the exam by using a standard ultrasound scanner (AixPlorer; SuperSonic Imagine, Aix-en-Provence, France). The patient was placed in a supine position with both arms raised to adequately expose the breast area. Starting from the upper outer quadrant, the scanning continued gradually in a clockwise manner from the breast edges towards the nipple. Bilateral breasts were both scanned. Sonographic characteristics recorded included tissue composition, lesion-related parameters (shape, orientation, margin, echo pattern, posterior features), calcifications, associated features (architectural distortion, duct changes, skin changes, edema, vascularity, elasticity assessment), and other features (cysts, lymph nodes, vascular abnormalities, fat necrosis).

### Shear-wave elastography

After the standard ultrasound evaluation, the probe was then placed on the skin to locate the lesion again. The level with the largest cross-sectional area was identified and selected, followed by switching to the SWE elasticity imaging mode. The sonographer then instructed the patient to hold their breath for 3 s and capture the image. The quantitative analysis sampling box (Q-box) was placed to cover the entire lesion as much as possible, with no red compression marks on the box outlines. The Q-box was then adjusted to cover the area with high elasticity surrounding the lesion. The areas extending beyond the Q-box were divided into multiple sections and measured individually. The elastic parameters included the maximum elastic modulus (E-max), average elastic modulus (E-mean), elastic standard deviation (E-sd), and lesion-to-fat elastic ratio (E-ratio). The lesion was measured 3 times, and the average was calculated.

### Magnetic resonance imaging

Pre-menopausal patients underwent breast MRI using a 3.0T MRI machine (MAGNETOM Skyra; Siemens AG, Erlangen, Germany) during the 7<sup>th</sup> to 14<sup>th</sup> day of their menstrual cycle. No time restrictions applied to post-menopausal patients. The patient was placed in a prone position, and the breasts were appropriately positioned using a dedicated 4-channel coil. Non-enhanced studies included continuous axial slices (thickness: 3 mm, distance factor = 0), and T1-weighted images were captured using turbo spin-echo sequences, while T2-weighted fat-saturated images were obtained via short tau inversion

recovery sequences. Dynamic contrast-enhanced studies used three-dimensional (3D) T1-weighted gradient-echo sequences with the following parameters: repetition time (TR)/echo time (TE): 4.66/1.68 ms; matrix: 448 × 362; field of view. Gadoteric acid was intravenously injected at a dose of 0.2 mL/kg, followed by a 15 mL saline flush. The post-contrast imaging was repeated 5 times. Image processing included subtraction (obtained by subtracting pre-contrast images from the 5 sets of post-contrast images on a pixel-by-pixel basis), multi-planar reconstruction, maximum intensity projection, and time-intensity curves (TIC). The size, shape, border, intensity, and enhancement on the MRI imaging were documented.

## Statistical analyses

Statistical analyses were performed using IBM SPSS v. 21.0 (IBM Corp., Armonk, USA). Continuous variables were expressed as means and standard deviation (SD) if the data were normally distributed. Normality was assessed using the Shapiro–Wilk test for sample sizes between 10 and 50 ( $n = 35$  for the malignant group), and by examining skewness values and Q–Q plots for larger samples ( $n = 64$  for the benign group). Skewness values close to 0 and data points aligning closely along the diagonal in Q–Q plots were considered indicative of normal distribution. For variables that did not meet the normality assumption, data were presented as median (Q1, Q3). Categorical variables were expressed as numbers or proportions (%).

For normally distributed continuous variables, we conducted an independent samples Student's *t*-test to compare differences between the 2 groups, with Welch's correction applied if variances were unequal (assessed with Levene's test). For non-normally distributed continuous variables, Mann–Whitney *U* test was used as a nonparametric alternative to compare the 2 groups. For categorical variables, Pearson's  $\chi^2$  test was used to assess independence and compare proportions between the groups.

Diagnostic performance metrics, including sensitivity, specificity, positive predictive value (PPV), negative predictive value (NPV), and accuracy, were calculated and reported as descriptive statistics without statistical comparisons. The receiver operating characteristic (ROC) curve was plotted, and the area under the curve (AUC) was calculated to assess diagnostic performance. DeLong's test, implemented using the `roc.test(roc1, roc2, method="delong")` function in R (R Foundation for Statistical Computing, Vienna, Austria), was conducted to compare AUC values across diagnostic modalities.

For analyses involving multiple comparisons, Bonferroni correction was applied to control for type I error, with adjusted significance thresholds calculated based on the number of comparisons. The significance threshold was adjusted for the number of comparisons made to reduce the risk of false positives. However, for exploratory

analyses (e.g., baseline clinical characteristics, evaluation of SWE, ultrasound, and MRI features), no correction for multiple comparisons was applied. Given the exploratory nature of these analyses, the statistical significance was defined as  $p < 0.05$ .

## Results

### Clinical characteristics of included patients

A total of 99 patients were enrolled in this study; 64 had benign lesions, while 35 had malignant diseases, including 5 invasive ductal carcinomas, 7 cases of ductal carcinoma in situ, 5 mucinous carcinomas, 5 invasive lobular carcinomas, 6 solid papillary carcinomas, 3 borderline phyllodes tumors, and 4 advanced lymphomas. As shown in Table 1, there were significant differences in the age of patients with ( $49.33 \pm 8.71$  vs  $53.49 \pm 6.47$ ;  $t(97) = -2.47$ ,  $p = 0.015$ ), BMI ( $24.39$  ( $22.45, 26.27$ ) vs  $25.78$  ( $23.67, 27.69$ );  $z = 2.10$ ,  $p = 0.036$ ) and the lesions size ( $1.70$  cm vs  $2.07$  cm;  $t(97) = -4.19$ ,  $p < 0.001$ ) between the benign group and malignant group. Also, malignant group patients tend to have more family members with a oncologic diagnosis ( $42.9\%$  vs  $20.3\%$ ;  $\chi^2 = 5.67$ , degrees of freedom (df) = 1,  $p = 0.017$ ), higher proportion of menopause status ( $51.4\%$  vs  $29.7\%$ ;  $\chi^2 = 4.57$ , df = 1,  $p = 0.033$ ) and histology grading III ( $42.9\%$  vs  $17.2\%$ ;  $\chi^2 = 10.72$ , df = 2,  $p = 0.005$ ). There was no statistically significant difference in lesion laterality between the benign and malignant groups ( $\chi^2 = 3.41$ , df = 1,  $p = 0.065$ ) (Table 1).

### Shear-wave elastography evaluation of breast lesions

Table 2 summarizes the 4 SWE parameters measured. The malignant group demonstrated higher E-max ( $151.96$  kPa vs  $69.65$  kPa;  $t(97) = -9.66$ ,  $p < 0.001$ ), E-mean ( $92.30 \pm 13.05$  vs  $30.04 \pm 9.28$ ;  $t(53) = -24.97$ ,  $p < 0.001$ ), E-sd ( $13.09 \pm 2.45$  vs  $8.98 \pm 2.47$ ;  $t(97) = -7.93$ ,  $p < 0.001$ ), and E-ratio ( $14.77 \pm 3.50$  vs  $3.39 \pm 0.80$ ;  $t(35) = -18.99$ ,  $p < 0.001$ ) compared to the benign group (Table 2). Representative SWE images from the malignant and benign groups are presented in Fig. 1.

### Ultrasound evaluation of breast lesions

The incidence of discovering a mass in the malignant cohort was higher than that in the benign group ( $37.1\%$  vs  $14.1\%$ ;  $\chi^2 = 6.97$ , df = 1,  $p = 0.008$ ). It is also more likely to detect heterogeneous echogenicity in malignant lesions ( $45.7\%$  vs  $15.6\%$ ;  $\chi^2 = 10.58$ , df = 1,  $p = 0.001$ ). Benign lesions tended to have well-defined borders ( $\chi^2 = 19.92$ , df = 1,  $p < 0.001$ ) and regular shapes ( $\chi^2 = 11.25$ , df = 1,  $p = 0.001$ ). Calcifications were more frequently detected in patients with malignant diseases ( $\chi^2 = 6.24$ , df = 1,  $p = 0.013$ ). There was a higher



Table 1. Clinical characteristics of included patients

Variable		Benign group (n = 64)	Malignant group (n = 35)	t/Z/p	df	p-value
Age [years]		49.33 ±8.71	53.49 ±6.47	−2.47	97	0.015
BMI [kg/m²]		24.39 (22.45, 26.27)	25.78 (23.67, 27.69)	2.10	97	0.036
Family oncology history, n (%)	no	51 (79.7)	20 (57.1)	5.67	1	0.017
	yes	13 (20.3)	15 (42.9)			
Menopause status, n (%)	no	45 (70.3)	17 (48.6)	4.57	1	0.033
	yes	19 (29.7)	18 (51.4)			
Lesion size [cm]		1.70 ±0.39	2.07 ±0.45	−4.19	97	<0.001
Lesion side, n (%)	left	26 (40.6)	21 (60.0)	3.41	1	0.065
	right	38 (59.4)	14 (40.0)			
Histology grading, n (%)	I	34 (53.1)	8 (22.9)	10.72	2	0.005
	II	19 (29.7)	12 (34.3)			
	III	11 (17.2)	15 (42.9)			

Data were presented as mean ± standard deviation (±SD), median (Q1, Q3) or n (%). Independent samples t-test was used for normally distributed continuous variables, Mann–Whitney U test was used for non-normally distributed continuous variables, and  $\chi^2$  test was used for categorical variables; df – degrees of freedom; BMI – body mass index.

Table 2. Shear-wave elastography (SWE) evaluation of breast lesions

Variable	Benign group (n = 64)	Malignant group (n = 35)	t	df	p-value
E-max	69.65 ±36.64	151.96 ±46.94	−9.66	97	<0.001
E-mean	30.04 ±9.28	92.30 ±13.05	−24.97	53 (Welch)	<0.001
E-sd	8.98 ±2.47	13.09 ±2.45	−7.93	97	<0.001
E-ratio	3.39 ±0.80	14.77 ±3.50	−18.99	36 (Welch)	<0.001

Data were presented as mean ± standard deviation (±SD). Welch’s t-test was applied for E-mean and E-ratio due to unequal variances between groups, while the independent samples t-test was used for E-max and E-sd. df – degrees of freedom.

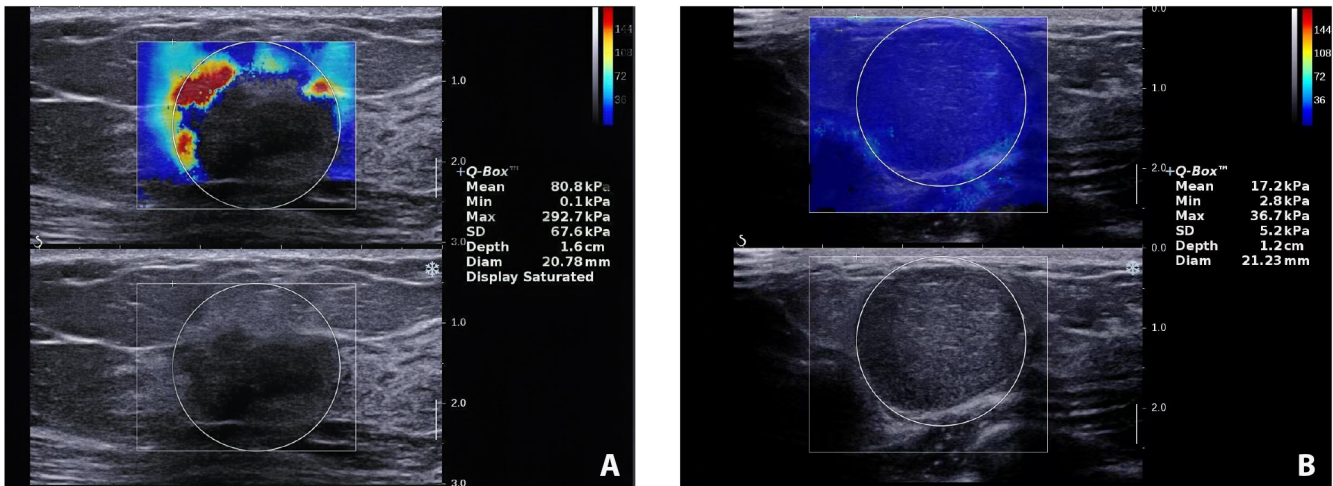

Fig. 1. Shear-wave elastography (SWE) images of breast lesions showing stiffness differences between malignant and benign lesions. A. Malignant breast lesion with high stiffness and heterogeneity, indicated by an E-mean of 80.8 kPa and E-max of 292.7 kPa in the Q-Box (measurement area). The color scale on the right shows stiffness values, with red indicating higher stiffness; B. Benign breast lesion with lower, more uniform stiffness, with an E-mean of 17.2 kPa and E-max of 36.7 kPa. The lesion appears primarily in blue on the color scale, reflecting lower stiffness

proportion of malignant lesions showing posterior attenuation (42.9% vs 21.9%;  $\chi^2 = 4.81$ , df = 1, p = 0.028). Benign lesions were less likely to be associated with abnormal axillary

node findings (76.6% vs 34.3%;  $\chi^2 = 17.01$ , df = 1, p < 0.001) (Table 3). The typical ultrasound images from the malignant and benign groups are shown in Fig. 2.

**Table 3.** Ultrasound evaluation of breast lesions

Variable		Benign group (n = 64)	Malignant group (n = 35)	2	df	p-value
Mass presentation, n (%)	no	55 (85.9)	22 (62.9)	6.97	1	0.008
	yes	9 (14.1)	13 (37.1)			
Echo, n (%)	hypoechoic	54 (84.4)	19 (54.3)	10.58	1	0.001
	heterogenous echogenicity	10 (15.6)	16 (45.7)			
Borders, n (%)	well-defined	56 (87.5)	16 (45.7)	19.92	1	0.001
	poor-defined	8 (12.5)	19 (54.3)			
Shape, n (%)	regular	58 (90.6)	22 (62.9)	11.25	1	0.001
	irregular	6 (9.4)	13 (37.1)			
Calcifications, n (%)	no	53 (82.8)	21 (60.0)	6.24	1	0.013
	yes	11 (17.2)	14 (40.0)			
Posterior attenuation, n (%)	no	50 (78.1)	20 (57.1)	4.81	1	0.028
	yes	14 (21.9)	15 (42.9)			
Axillary abnormal nodes, n (%)	no	49 (76.6)	12 (34.3)	17.10	1	<0.001
	yes	15 (23.4)	23 (65.7)			

Data were presented as n (%);  $\chi^2$  test was used to compare categorical variables between groups; df – degrees of freedom.



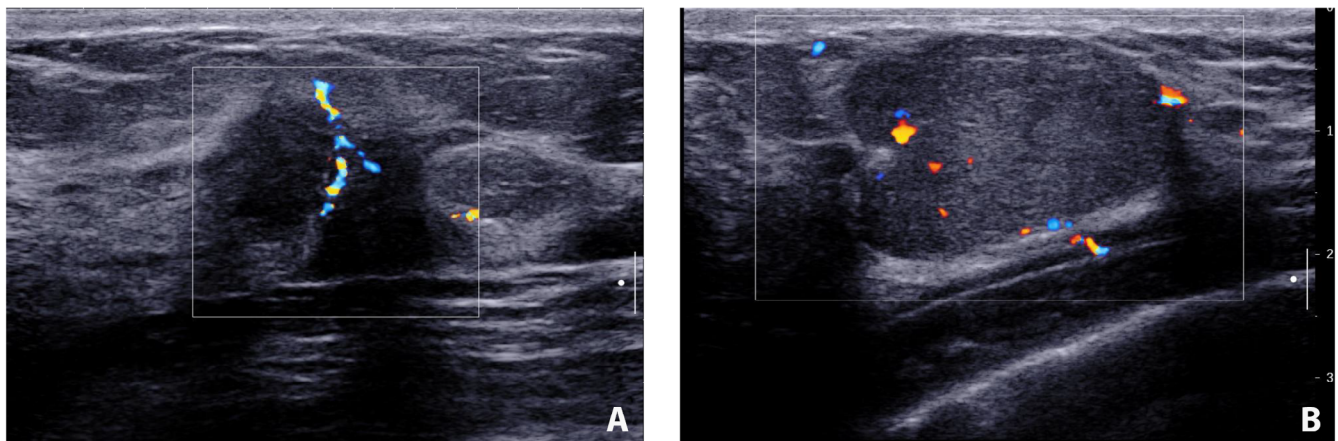

**Fig. 2.** Ultrasound images of malignant and benign breast lesions with color Doppler imaging. A. Malignant breast lesion showing heterogeneous echogenicity, irregular shape and posterior attenuation. Color Doppler imaging demonstrates irregular vascularization, which is indicative of neovascularization within the tumor; B. Benign breast lesion displaying well-defined borders, regular shape and homogeneous echogenicity. Color Doppler imaging shows minimal and regular vascularization, typical of benign lesions

## Magnetic resonance imaging evaluation of breast lesions

The shape and border differences of lesions evaluated with MRI were similar to the ultrasound features. More irregular shapes were found in malignant group compared to patients with the benign group (48.6% vs 23.4%;  $\chi^2 = 6.53$ ,  $df = 1$ ,  $p = 0.011$ ) and more lesions with poor-defined borders were identified (51.4% vs 26.6%;  $\chi^2 = 6.12$ ,  $df = 1$ ,  $p = 0.013$ ). The benign group demonstrated more homogeneous enhancement, whereas the malignant group showed greater heterogeneity ( $\chi^2 = 14.74$ ,  $df = 1$ ,  $p < 0.001$ ). The average apparent diffusion coefficient (ADC) was 1.18 (0.95, 1.34) in the malignant group, which was higher than 0.80 (0.65, 0.91) in the benign group ( $z = 6.14$ ,  $p < 0.001$ ). Type III time-intensity curves (TICs) were more frequently

observed in the malignant group compared to the benign group (51.4% vs 25%). Conversely, type I and type II TICs were more commonly seen in the benign group (42.2% vs 17.1% and 32.8% vs 31.4%, respectively). The differences were statistically significant ( $\chi^2 = 8.87$ ,  $df = 2$ ,  $p = 0.012$ ) (Table 4). The typical MRI images and TIC from the malignant and benign groups are shown in Fig. 3.

## Diagnostic value evaluation

Pathologic diagnosis was used as the gold standard. When evaluating the lesions using individual modality, SWE detected 22 true positive cases and 42 true negative cases. Similarly, ultrasound was also able to detect 22 true positive cases and 40 true negative cases. As for MRI, it had more false negative cases and fewer true negative cases

**Table 4.** Magnetic resonance imaging (MRI) evaluation of breast lesions

Variable		Benign group (n = 64)	Malignant group (n = 35)	t/Z/ <sup>2</sup>	df	p-value
Shape, n (%)	round/oval	49 (76.6)	18 (51.4)	6.53	1	0.011
	irregular	15 (23.4)	17 (48.6)			
Borders, n (%)	well-defined	47 (73.4)	17 (48.6)	6.12	1	0.013
	poor-defined	17 (26.6)	18 (51.4)			
Enhancement, n (%)	homogenous	53 (82.8)	16 (45.7)	14.74	1	<0.001
	heterogeneous/circular	11 (17.2)	19 (54.3)			
ADC		0.80 (0.65, 0.91)	1.18 (0.95, 1.34)	6.14	78	<0.001
TIC, n (%)	type I	27 (42.2)	6 (17.1)	8.87	2	0.012
	type II	21 (32.8)	11 (31.4)			
	type III	16 (25.0)	18 (51.4)			

Data were presented as median (Q1, Q3) or n (%); Mann–Whitney U test was used for non-normally distributed continuous variables and  $\chi^2$  test was used for categorical variables. ADC – apparent diffusion coefficient; TIC – time-intensity curves; df – degrees of freedom.



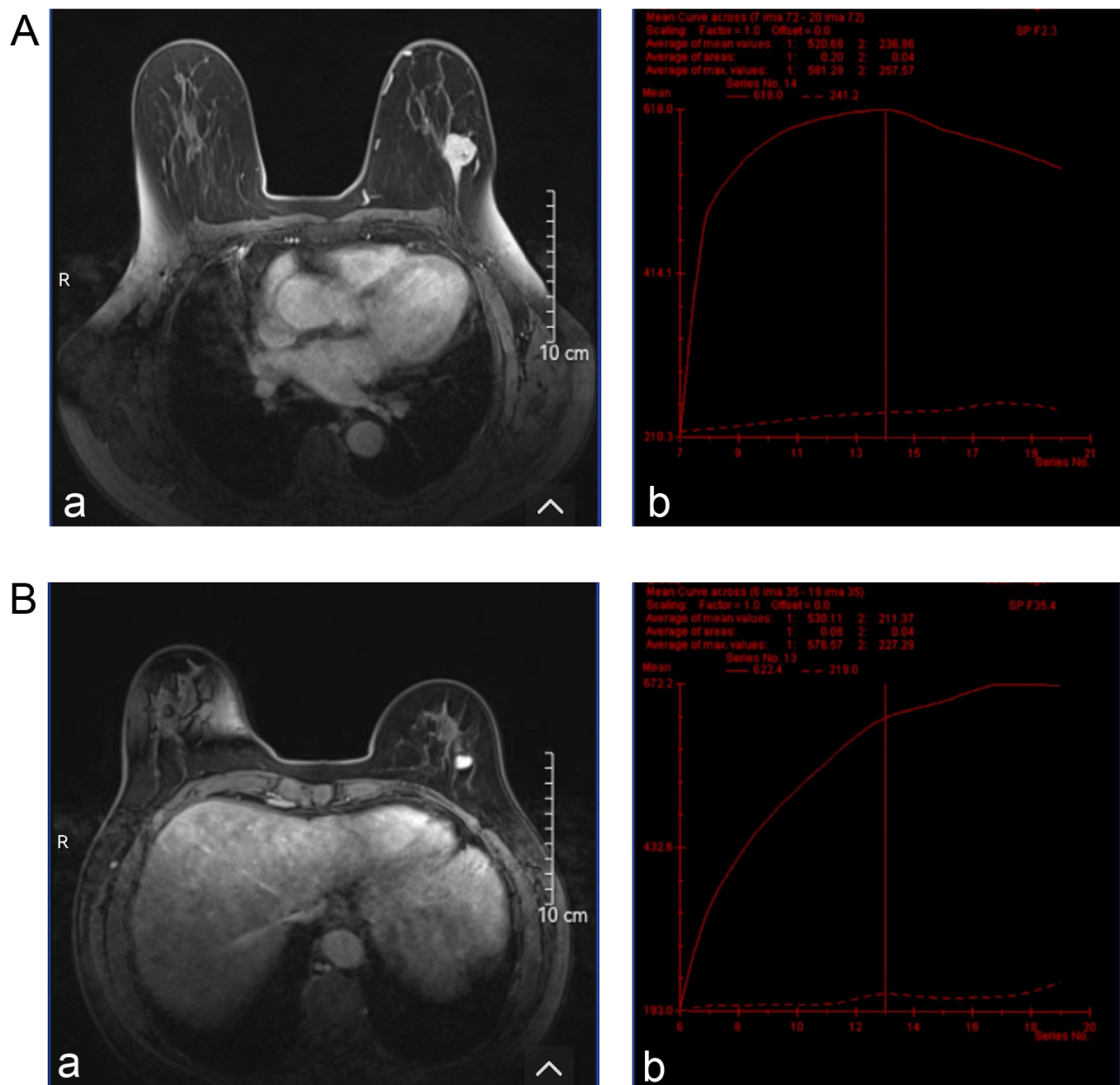

**Fig. 3.** Magnetic resonance imaging (MRI) images and time-intensity curves (TIC) for malignant and benign breast lesions. A. Malignant breast lesion: MRI image showing irregular shape and heterogeneous enhancement, characteristics commonly associated with malignancy (a) and corresponding TIC shows a rapid initial enhancement followed by a washout phase (type III), which is indicative of aggressive tumor behavior (b); B. Benign breast lesion: MRI image displaying well-defined borders and homogeneous enhancement, typical of benign features (a) and corresponding TIC shows gradual and persistent enhancement (type I), which is characteristic of benign lesions (b)

**Table 5.** Diagnostic results of shear-wave elastography (SWE), ultrasound, magnetic resonance imaging (MRI), and their combination

Diagnostic modality	True positive, n	False positive, n	True negative, n	False negative, n
SWE	22	22	42	13
Ultrasound	22	24	40	13
MRI	23	25	39	12
Combination	33	7	57	2

**Table 6.** Diagnostic value evaluation of shear-wave elastography (SWE), ultrasound, magnetic resonance imaging (MRI), and their combination

Diagnostic modality	Sensitivity (%)	Specificity (%)	PPV (%)	NPV (%)	Accuracy (%)
SWE	62.9	65.6	50.0	76.4	64.6
Ultrasound	62.9	62.5	47.8	75.5	62.6
MRI	65.7	60.9	47.9	76.5	62.6
Combination	94.3	89.1	82.5	96.6	90.9

PPV – positive predictive value; NPV – negative predictive value.



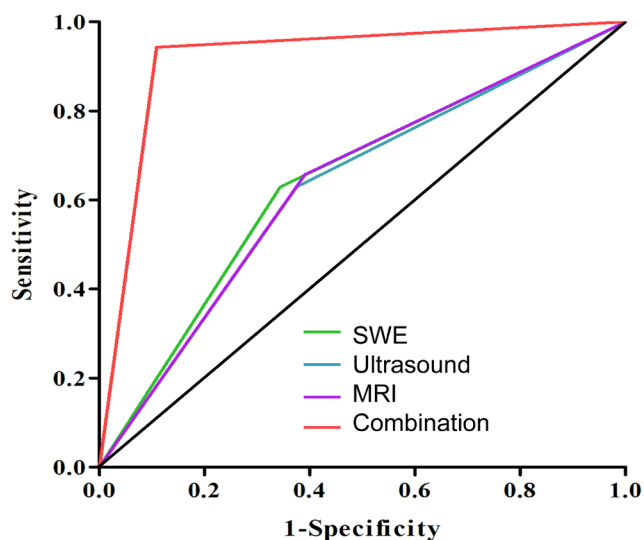

**Fig. 4.** Receiver operating characteristic (ROC) curves for diagnostic performance of shear-wave elastography (SWE), ultrasound, magnetic resonance imaging (MRI), and their combination. Area under the curve (AUC) of SWE: 0.642 (0.528–0.757), AUC of ultrasound: 0.627 (0.511–0.742), AUC of MRI: 0.633 (0.518–0.748), AUC of the combination: 0.917 (0.853–0.980). The AUC represents the overall diagnostic accuracy, with higher values indicating better performance

(Table 5). When all 3 modalities were combined, the diagnostic approach most closely matched the pathological results, identifying 33 true positive cases and 57 true negative cases. It also yielded the lowest false positive and false negative cases (Table 5).

Magnetic resonance imaging demonstrated the highest sensitivity for detecting malignancies (65.7%), while SWE had the highest specificity (65.6%) and the highest positive predictive value (PPV; 50.0%). Magnetic resonance imaging also showed a strong negative predictive value (NPV; 76.5%). The diagnostic accuracy of SWE, ultrasound and MRI was comparable, with SWE having the highest accuracy (64.6%). When combining all 3 modalities, the diagnostic performance improved substantially, with

sensitivity increasing to 94.3% and specificity reaching 89.1%. The combination also yielded the highest PPV (82.5%) and NPV (96.6%), resulting in an overall accuracy of 90.9% (Table 6).

Figure 4 demonstrates the ROC of each modality as well as the combination of 3 techniques. The AUC values were as follows: SWE (0.642), ultrasound (0.627), MRI (0.633), and the combination of all 3 modalities (0.917). Pairwise comparisons using DeLong's test showed that the AUC for the combined modalities was significantly higher than those for individual modality ( $p_{\text{adjusted}} < 0.001$ ). However, no significant differences were observed between SWE, ultrasound and MRI ( $p_{\text{adjusted}} > 0.05$  for all comparisons) (Table 7).

## Discussion

Early diagnosis of breast cancer is critical for determining appropriate management strategies and improving patient outcomes; however, current screening and diagnostic modalities still require further refinement. Although SWE can enhance diagnostic efficacy when used alongside ultrasound,<sup>17,19</sup> it has not yet been incorporated into the BI-RADS system. Interestingly, the combined use of all 3 commonly employed modalities for diagnostic assistance has only rarely been explored. Our study identified that using SWE alone did not yield significant diagnostic benefit, but combining it with ultrasound and MRI showed the sensitivity of 94.3% and the specificity 89.1%, which was significantly higher than single modality evaluation. Our results suggest the potential and value of combining 3 different imaging modalities to enhance diagnostic accuracy, warranting further investigation.

Our results from the ultrasound evaluations underscore the salient differences between benign and malignant breast lesions. Previous literature highlights similar distinctions. The higher frequency of mass presentation



**Table 7.** Comparison of area under the curve (AUC) values for shear-wave elastography (SWE), ultrasound, magnetic resonance imaging (MRI), and their combination

Comparison	AUC 1	AUC 2	p-value	Adjusted p-value
Combination vs SWE	0.917	0.642	<0.001	<0.001
Combination vs ultrasound	0.917	0.627	<0.001	<0.001
Combination vs MRI	0.917	0.633	<0.001	<0.001
SWE vs MRI	0.642	0.633	0.45	1.000
SWE vs ultrasound	0.642	0.627	0.65	1.000
MRI vs ultrasound	0.633	0.627	0.75	1.000

Data were presented as n. DeLong's test was used to compare the diagnostic performance metrics across the 4 modalities. Adjusted p-values higher than 1 were presented as p = 1, as p-values cannot exceed this value.

in malignant lesions compared to benign ones (37.1% vs 14.1%) aligns with findings by Berg et al.,<sup>20</sup> who emphasized that malignant masses are more prominently visualized on ultrasound. This observation of a higher proportion of cases with heterogeneity, calcifications and posterior attenuation in malignant lesions also matches the previous findings.<sup>21–23</sup> Lastly, the markedly higher association of malignant lesions with abnormal axillary lymph node findings compared to benign lesions (65.7% vs 23.4%) reinforces the diagnostic importance of nodal assessment in breast imaging, as highlighted by Lee et al.<sup>24</sup> In our study, we found the sensitivity, specificity, PPV, NPV, and AUC of ultrasonography to be 62.9%, 62.5%, 47.8%, 75.5%, and 0.627 respectively. The average diagnostic efficacy was lower than reported in studies,<sup>11,25,26</sup> which could be due to geographic location and small samples in this study.

Magnetic resonance imaging evaluations of breast lesions presented in our study align with some of our ultrasound results, emphasizing the differences between benign and malignant lesions. Malignant lesions consistently exhibited irregular shapes (48.6% vs 23.4%,  $p = 0.011$ ), poorly defined borders (51.4% vs 26.6%,  $p = 0.013$ ) and heterogeneous enhancement patterns, consistent with findings in the literature.<sup>27–29</sup> Notably, the higher average ADC values in malignant lesions (1.18 vs 0.80,  $p < 0.001$ ) reaffirm their diagnostic significance.<sup>30</sup> The distribution of TIC types further differentiated the lesions, with type III being predominant in malignancies, aligning with prior studies.<sup>31,32</sup> Meanwhile, MRI, recognized for its superior soft tissue contrast, demonstrated a sensitivity of 65.7%, specificity of 60.9% and an AUC of 0.633 in our study – values that are lower than those reported in previous literature.<sup>33,34</sup> This discrepancy may be attributed to our relatively small sample size and the inclusion of a substantial number of benign cases, suggesting that despite the lower performance in this study, MRI retains significant diagnostic value in detecting malignant breast lesions.

The SWE evaluation in our cohorts demonstrated that the elastic parameters (E-max, E-mean, E-sd, and E-ratio) in the malignant lesions were all significantly higher than those in benign diseases. Our results are consistent with

the findings by Schaefer et al. that significantly higher elasticity in malignant lesions was observed.<sup>11</sup> Though the exact mechanism of the “stiffness” of malignant lesions is unknown, several possibilities have been proposed. Wang's team evaluated the extracellular matrix (ECM) components in benign and malignant breast lesions and found a higher concentration of collagen and elastic fibers in the ECM of cancerous tissues. These findings suggest that alterations in ECM composition may contribute to the increased stiffness observed on ultrasound elastography.<sup>35</sup> Xue et al. conducted a more in-depth molecular investigation and found that hypoxia-inducible factor 1-alpha (HIF-1 $\alpha$ ), in conjunction with Kindlin-2, plays a role in promoting collagen formation in breast cancer tissues.<sup>36,37</sup> Other possible mechanism might involve more intense immune response around cancer cells or rapid growth of cancer cells, which all remains to be proven by more research.

Although the diagnostic potential of SWE is well recognized, its integration into clinical guidelines has been delayed due to several limitations. Key barriers to implementation include operator dependency, variability in cut-off thresholds, limited equipment availability, and the high cost of elastography devices. These factors continue to hinder the adoption of SWE into standardized diagnostic protocols.<sup>5,18</sup> Addressing these barriers, such as through the standardization of diagnostic thresholds and increased availability of training programs for healthcare professionals, may help facilitate its adoption in clinical practice. Nevertheless, our study demonstrated that using SWE alone yielded a sensitivity of 62.9%, specificity of 62.5%, PPV of 50%, NPV of 76.4%, and an AUC of 0.642. These findings align with those reported by Evans et al.,<sup>38</sup> who observed that while SWE and greyscale BI-RADS had comparable diagnostic performance individually, their combination significantly improved sensitivity – reaching 100% for malignancy detection. Shi et al. also evaluated the combined use of SWE and greyscale ultrasound in 251 patients and reported similarly improved diagnostic performance, with a sensitivity of 96.7% and an accuracy of 93.8%.<sup>19</sup> Shear-wave elastography has rarely been combined with MRI, as both are typically employed as independent imaging

modalities for lesion assessment. The study by Plecha et al. demonstrated that using SWE-based second-look ultrasound following MRI can improve the detection rate of breast cancers.<sup>39</sup> In our study, we integrated all 3 imaging modalities – ultrasound, SWE and MRI – for the initial assessment and found that this comprehensive approach significantly enhanced diagnostic performance, achieving a sensitivity of 94.3%, specificity of 89.1%, PPV of 82.5%, NPV of 96.6%, and an AUC of 0.917. There were limited studies available for direct comparison; however, our results demonstrated a relatively favorable diagnostic performance when SWE was added to ultrasound alone.<sup>17,19,40</sup> Although the diagnostic accuracy of SWE in our study appeared lower than that reported in previous studies,<sup>17</sup> this discrepancy may be attributed to our relatively small sample size and potential inconsistencies in the application of the SWE technique. Additionally, our combination results highlighted the emerging need to investigate and evaluate the multimodal approach for early breast cancer diagnosis.

Besides the diagnostic value of SWE, its capability to be integrated in breast cancer prognosis prediction has also been investigated. Higher E-ratio has been reported to be associated with negative hormonal receptor expression and positive p53 and Ki-67.<sup>41</sup> Chang et al. studied 337 patients with invasive breast cancer and found that elevated elastic parameters were significantly associated with more aggressive tumor subtypes.<sup>42</sup> Another research group reported similar findings and additionally observed that high tissue elasticity was associated with nodal metastases.<sup>43</sup> Furthermore, a growing body of evidence supports the use of SWE in predicting responses to neoadjuvant chemotherapy.<sup>25,44,45</sup> While these aspects were beyond the scope of our study, the encouraging results underscore the prognostic potential of SWE and its possible role in informing future treatment strategies for patients with breast cancer.

## Limitations

Our study has several limitations. First, this is a single-center retrospective study, and our sample size is relatively small. Second, the inter-observer reliability of SWE is not consistent;<sup>46</sup> thus, the interpretation and techniques performed may not be completely standard. Third, since mammography is not frequently used as an initial assessment modality in China, we did not include it in our study, which might limit the generality of our findings to countries that place more emphasis on screening mammography. Moreover, although the Bonferroni correction was applied to some hypotheses to control for type I error, it was not consistently applied across all comparisons, thereby increasing the risk of false positives – particularly in exploratory analyses. This limitation should be considered when interpreting the results. Future research should implement more rigorous adjustments for multiple comparisons to reduce the risk of type I error.

## Conclusions

Shear-wave elastography exhibits similar diagnostic performance as ultrasound and MRI when used as single modality. However, when combining all 3 together, it can yield significantly higher sensitivity, specificity, PPV, NPV, and accuracy. Future studies should focus on how to integrate SWE into BI-RADS system for more accurate detection for malignancies.

## Data availability

The datasets generated and/or analyzed during the current study are available from the corresponding author on reasonable request.

## Consent for publication

Not applicable.

## Use of AI and AI-assisted technologies

Not applicable.

## ORCID iDs

Wen-Yan Zhou  <https://orcid.org/0009-0006-0489-5421>  
 Lian-Lian Zhang  <https://orcid.org/0000-0003-0966-4228>  
 Xiao Zhou  <https://orcid.org/0009-0007-5312-1067>  
 Xian-Bin Pan  <https://orcid.org/0009-0009-4960-2276>  
 Long-Xiu Qi  <https://orcid.org/0009-0004-4914-8097>

## References

- Vaiphei KK, Prabakaran A, Snigdha S, et al. Impact of PEGylated liposomes on cytotoxicity of tamoxifen and piperine on MCF-7 human breast carcinoma cells. *J Drug Deliv Sci Technol*. 2024;102(Pt A):106331. doi:10.1016/j.jddst.2024.106331
- Bray F, Ferlay J, Soerjomataram I, Siegel RL, Torre LA, Jemal A. Global cancer statistics 2018: GLOBOCAN estimates of incidence and mortality worldwide for 36 cancers in 185 countries. *CA Cancer J Clin*. 2018;68(6):394–424. doi:10.3322/caac.21492
- DeSantis CE, Ma J, Goding Sauer A, Newman LA, Jemal A. Breast cancer statistics, 2017, racial disparity in mortality by state. *CA Cancer J Clin*. 2017;67(6):439–448. doi:10.3322/caac.21412
- Torre LA, Islami F, Siegel RL, Ward EM, Jemal A. Global cancer in women: Burden and trends. *Cancer Epidemiol Biomarkers Prev*. 2017;26(4):444–457. doi:10.1158/1055-9965.EPI-16-0858
- Wildeboer RR, Van Sloun RJG, Mannaerts CK, et al. Synthetic elastography using B-mode ultrasound through a deep fully convolutional neural network. *IEEE Trans Ultrason Ferroelect Freq Contr*. 2020;67(12):2640–2648. doi:10.1109/TUFFC.2020.2983099
- National Comprehensive Cancer Network (NCCN). Breast Cancer Version 4 (NCCN Guidelines). Plymouth Meeting, USA: National Comprehensive Cancer Network (NCCN); 2023. <https://www.nccn.org/guidelines/guidelines-detail?category=1&id=1419>. Accessed September 18, 2023.
- Moy L, Heller SL, Bailey L, et al. ACR Appropriateness Criteria® Palpable Breast Masses. *J Am Coll Radiol*. 2017;14(5 Suppl):S203–S224. doi:10.1016/j.jacr.2017.02.033
- American College of Radiology (ACR). BI-RADS® ACR Breast Imaging Reporting and Data System. Reston, USA: American College of Radiology (ACR); 2024. <https://www.acr.org/Clinical-Resources/Reporting-and-Data-Systems/BI-Rads>. Accessed March 1, 2025.
- Berg WA, Zhang Z, Lehrer D, et al; ACRIN 6666 Investigators. Detection of breast cancer with addition of annual screening ultrasound or a single screening MRI to mammography in women with elevated breast cancer risk. *JAMA*. 2012;307(13):1394–1404. doi:10.1001/jama.2012.388

10. Torge D, Bernardi S, Ciciarelli G, Macchiarelli G, Bianchi S. Dedicated protocol for ultrastructural analysis of farmed rainbow trout (*Oncorhynchus mykiss*) tissues with red mark syndrome. The skin: Part one. *Methods Protoc.* 2024;7(3):37. doi:10.3390/mps7030037
11. Schaefer FKW, Heer I, Schaefer PJ, et al. Breast ultrasound elastography: Results of 193 breast lesions in a prospective study with histopathologic correlation. *Eur J Radiol.* 2011;77(3):450–456. doi:10.1016/j.ejrad.2009.08.026
12. Fleury E de FC, Fleury JCV, Piato S, Roveda D. New elastographic classification of breast lesions during and after compression. *Diagn Interv Radiol.* 2009;15(2):96–103. PMID:19517379.
13. Regner DM, Hesley GK, Hangiandreou NJ, et al. Breast lesions: Evaluation with US strain imaging. Clinical experience of multiple observers. *Radiology.* 2006;238(2):425–437. doi:10.1148/radiol.2381041336
14. Burnside ES, Hall TJ, Sommer AM, et al. Differentiating benign from malignant solid breast masses with US strain imaging. *Radiology.* 2007;245(2):401–410. doi:10.1148/radiol.2452061805
15. Athanasiou A, Tardivon A, Tanter M, et al. Breast lesions: Quantitative elastography with supersonic shear imaging. Preliminary results. *Radiology.* 2010;256(1):297–303. doi:10.1148/radiol.10090385
16. Evans A, Whelehan P, Thomson K, et al. Quantitative shear wave ultrasound elastography: Initial experience in solid breast masses. *Breast Cancer Res.* 2010;12(6):R104. doi:10.1186/bcr2787
17. Pillai A, Voruganti T, Barr R, Langdon J. Diagnostic accuracy of shear-wave elastography for breast lesion characterization in women: A systematic review and meta-analysis. *J Am Coll Radiol.* 2022;19(5):625–634.e0. doi:10.1016/j.jacr.2022.02.022
18. Cè M, D'Amico NC, Danesini GM, et al. Ultrasound elastography: Basic principles and examples of clinical applications with artificial intelligence. A review. *BioMedInformatics.* 2023;3(1):17–43. doi:10.3390/biomedinformatics3010002
19. Shi XQ, Li JL, Wan WB, Huang Y. A set of shear wave elastography quantitative parameters combined with ultrasound BI-RADS to assess benign and malignant breast lesions. *Ultrasound Med Biol.* 2015;41(4):960–966. doi:10.1016/j.ultrasmedbio.2014.11.014
20. Berg WA, Bandos AI, Mendelson EB, Lehrer D, Jong RA, Pisano ED. Ultrasound as the primary screening test for breast cancer: Analysis from ACRIN 6666. *J Natl Cancer Inst.* 2016;108(4):djv367. doi:10.1093/jnci/djv367
21. Tarchi SM, Pernia Marin M, Hossain MdM, Salvatore M. Breast stiffness, a risk factor for cancer and the role of radiology for diagnosis. *J Transl Med.* 2023;21(1):582. doi:10.1186/s12967-023-04457-0
22. Zhang S, Shao H, Li W, et al. Intra- and peritumoral radiomics for predicting malignant BI-RADS category 4 breast lesions on contrast-enhanced spectral mammography: A multicenter study. *Eur Radiol.* 2023;33(8):5411–5422. doi:10.1007/s00330-023-09513-3
23. Irshad A, Leddy R, Pisano E, et al. Assessing the role of ultrasound in predicting the biological behavior of breast cancer. *Am J Roentgenol.* 2013;200(2):284–290. doi:10.2214/AJR.12.8781
24. Lee B, Lim AK, Krell J, et al. The efficacy of axillary ultrasound in the detection of nodal metastasis in breast cancer. *Am J Roentgenol.* 2013;200(3):W314–W320. doi:10.2214/AJR.12.9032
25. Qi J, Wang C, Ma Y, et al. The potential role of combined shear wave elastography and superb microvascular imaging for early prediction the pathological response to neoadjuvant chemotherapy in breast cancer. *Front Oncol.* 2023;13:1176141. doi:10.3389/fonc.2023.1176141
26. Monticciolo DL, Newell MS, Moy L, Niell B, Monsees B, Sickles EA. Breast cancer screening in women at higher-than-average risk: Recommendations from the ACR. *J Am Coll Radiol.* 2018;15(3):408–414. doi:10.1016/j.jacr.2017.11.034
27. Li X, Fan Z, Jiang H, et al. Synthetic MRI in breast cancer: Differentiating benign from malignant lesions and predicting immunohistochemical expression status. *Sci Rep.* 2023;13(1):17978. doi:10.1038/s41598-023-45079-2
28. Ghuman N, Ambinder EB, Oluyemi ET, Sutton E, Myers KS. Clinical and imaging features of MRI screen-detected breast cancer. *Clin Breast Cancer.* 2024;24(1):45–52. doi:10.1016/j.clbc.2023.09.012
29. Billy CA, Darmiati S, Prihartono J. Diagnostic accuracy of diffusion weighted imaging compared to magnetic resonance spectroscopy in differentiation of benign and malignant breast lesions: A systematic review and meta-analysis. *Eur J Radiol.* 2023;168:111124. doi:10.1016/j.ejrad.2023.111124
30. Ozkul O, Sever I, Ozkul B. Assessment of apparent diffusion coefficient parameters and coefficient of variance in discrimination of receptor status and molecular subtypes of breast cancer. *Curr Med Imaging.* 2023;20:e060923220760. doi:10.2174/1573405620666230906092253
31. Li Y, Yang Z, Lv W, et al. Role of combined clinical-radiomics model based on contrast-enhanced MRI in predicting the malignancy of breast non-mass enhancements without an additional diffusion-weighted imaging sequence. *Quant Imaging Med Surg.* 2023;13(9):5974–5985. doi:10.21037/qims-22-1199
32. Li Y, Chen J, Yang Z, et al. Contrasts between diffusion-weighted imaging and dynamic contrast-enhanced MR in diagnosing malignancies of breast nonmass enhancement lesions based on morphologic assessment. *J Magn Reson Imaging.* 2023;58(3):963–974. doi:10.1002/jmri.28600
33. Aristokli N, Polycarpou I, Themistocleous SC, Sophocleous D, Mamais I. Comparison of the diagnostic performance of magnetic resonance imaging (MRI), ultrasound and mammography for detection of breast cancer based on tumor type, breast density and patient's history: A review. *Radiography.* 2022;28(3):848–856. doi:10.1016/j.radi.2022.01.006
34. Gao Y, Reig B, Heacock L, Bennett DL, Heller SL, Moy L. Magnetic resonance imaging in screening of breast cancer. *Radiol Clin North Am.* 2021;59(1):85–98. doi:10.1016/j.rcl.2020.09.004
35. Liu G, Zhang MK, He Y, Li XR, Wang ZL. Shear wave elasticity of breast lesions: Would it be correlated with the extracellular matrix components? *Gland Surg.* 2019;8(4):399–406. doi:10.21037/gs.2019.04.09
36. Xue X, Xue S, Wan W, Li J, Shi H. HIF-1α interacts with Kindlin-2 and influences breast cancer elasticity: A study based on shear wave elastography imaging. *Cancer Med.* 2020;9(14):4971–4979. doi:10.1002/cam4.3130
37. Xue X, Li J, Wan W, Shi X, Zheng Y. Kindlin-2 could influence breast nodule elasticity and improve lymph node metastasis in invasive breast cancer. *Sci Rep.* 2017;7(1):6753. doi:10.1038/s41598-017-07075-1
38. Evans A, Whelehan P, Thomson K, et al. Differentiating benign from malignant solid breast masses: Value of shear wave elastography according to lesion stiffness combined with greyscale ultrasound according to BI-RADS classification. *Br J Cancer.* 2012;107(2):224–229. doi:10.1038/bjc.2012.253
39. Plecha DM, Pham RM, Klein N, Coffey A, Sattar A, Marshall H. Addition of shear-wave elastography during second-look MR imaging-directed breast US: Effect on lesion detection and biopsy targeting. *Radiology.* 2014;272(3):657–664. doi:10.1148/radiol.14132491
40. Farghadani M, Barikbin R, Rezaei MH, Hekmatnia A, Aalinezhad M, Zare H. Differentiating solid breast masses: Comparison of the diagnostic efficacy of shear wave elastography and magnetic resonance imaging. *Diagnosis (Berl).* 2021;8(3):382–387. doi:10.1515/dx-2020-0056
41. Choi WJ, Kim HH, Cha JH, et al. Predicting prognostic factors of breast cancer using shear wave elastography. *Ultrasound Med Biol.* 2014;40(2):269–274. doi:10.1016/j.ultrasmedbio.2013.09.028
42. Chang JM, Park IA, Lee SH, et al. Stiffness of tumours measured by shear-wave elastography correlated with subtypes of breast cancer. *Eur Radiol.* 2013;23(9):2450–2458. doi:10.1007/s00330-013-2866-2
43. Kim HJ, Kim HH, Choi WJ, Chae EY, Shin HJ, Cha JH. Correlation of shear-wave elastography parameters with the molecular subtype and axillary lymph node status in breast cancer. *Clin Imaging.* 2023;101:190–199. doi:10.1016/j.clinimag.2023.06.006
44. Yuan S, Shao H, Na Z, Kong M, Cheng W. Value of shear wave elasticity in predicting the efficacy of neoadjuvant chemotherapy in different molecular types. *Clin Imaging.* 2022;89:97–103. doi:10.1016/j.clinimag.2022.06.008
45. Duan Y, Song X, Guan L, et al. Comparative study of pathological response evaluation systems after neoadjuvant chemotherapy for breast cancer: Developing predictive models of multimodal ultrasound features including shear wave elastography combined with puncture pathology. *Quant Imaging Med Surg.* 2023;13(5):3013–3028. doi:10.21037/qims-22-910
46. Togawa R, Pfof A, Büsch C, et al. Intra- and interobserver reliability of shear wave elastography in breast cancer diagnosis. *J Ultrasound Med.* 2024;43(1):109–114. doi:10.1002/jum.16344